

10 day old premature infant

Abdominal Distention

AP supine views of the chest and abdomen



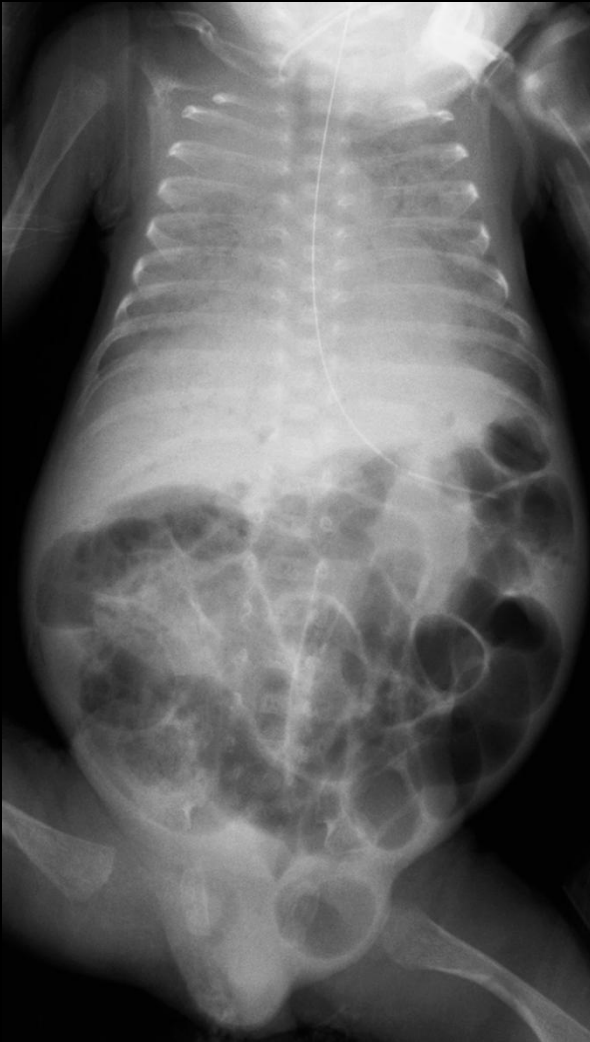

Lt lateral decubitus

